

LETTER TO THE EDITOR

Primary mediastinal large B-cell lymphoma that occurs in an unexpected localization

Beklenmedik bir lokalizasyonda ortaya çıkan primer mediastinal büyük B hücreli lenfoma

Merve İnceman¹, Umur Anıl Pehlivan², Tugba Toyran³, Recep Özdek⁴, Semra Paydaş⁵

¹Department of Pathology, Van Training and Research Hospital, Van, Turkey

²Department of Radiology, Baskent University Adana Aplication and Research Center, Turkey

³Cukurova University Faculty of Medicine, Department of Pathology, ⁵Department of Medical Oncology, Adana, Turkey ⁴Department of Neurosurgery, Van Ercis State Hospital, Van, Turkey

To the Editor,

Primary mediastinal large B-cell lymphoma (PMLBCL) is a mature aggressive large B-cell lymphoma of putative thymic B-cell origin arising in the mediastinum, with distinctive clinical, immunophenotypic, genotypic, and molecular features. Cases that arise outside the mediastinum are very uncommon¹. The vast majority of patients with PMLBCL present with a localized anterior mediastinal mass in the thymic area. The mass is often bulky and frequently invades adjacent structures, such as the lungs, pleura, and pericardium. Patients present with cough, dyspnea, chest pain, and superior vena cava syndrome².

A 27-year-old woman presented with weakness and loss of sensation in her legs. On examination, muscle strength was 1/5 in lower extremities, hypoesthesia under T6, and loss of pain sensation were detected. Thoracal MRI showed a mass originating from the posterior mediastinum. This mass had an extramedullary, extradural component at the right T5-6 foramina indenting to the spinal canal, extending craniocaudally from the middle mediastinum to the level of the aortic hiatus. There was significant spinal cord compression. There was also involved in the T4 and T5 vertebrates and fourth-fifth right costovertebral joints. These findings suggest a mass with a neurogenic origin.

However, lymphoma should be thought of in the differential diagnosis. Total laminectomy was performed and spinal cord compression was corrected. Pathological examination of the mass revealed atypical lymphoid cells with medium-large size, eosinophilic and clear cytoplasm. There were within marked alveolar clusters sclerosis. Immunohistochemical analysis showed CD20, CD30, LCA, Pax5, CD23, and MAL expression. Diffuse Large B-cell Lymphoma (DLBCL), NOS, which we expect to see more frequently, is included in the differential diagnosis of a lymphoma located in the posterior mediastinum and invading the spinal cord. In our case CD23 and MAL expression with morphological findings supported PMLBCL. The sensitivity and specificity of MAL expression ranged between 58-72% and 97-100%, respectively^{2,3}. CD23 expression is also useful in distinguishing PMLBCL from DLBCL^{3,4}.

The presence of PMLBCL cases without anterior mediastinal disease raises the question of the origin of PMLBCL as in our case. There are 2 hypotheses about the localization of these lesions: 1- some cases arise from an ectopic thymus, 2-there is a small, undetectable lymphoma in the thymus, but this is difficult to substantiate⁴. In our case, there was no ectopic thymus residue. PMLBCL should be distinguished from DLBCL, due to the different biology and outcome of PMLBCL⁵.

Address for Correspondence: Dr. Merve İnceman, Department of Pathology, Van Training and Research Hospital, Van, Turkey E-mail: merveinceman@gmail.com Received: 18.12.2022 Accepted: 21.01.2023 Cilt/Volume 48 Yıl/Year 2023

In conclusion, PMLBCL may be seen with abnormal localization and clinical presentation. Immunohistochemical profile including MAL is helpful to detect these cases.

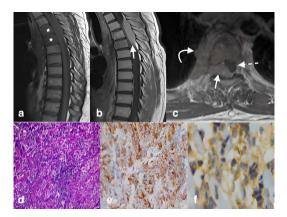

Figure 1. Sagittal pre-contrast T1-weighted images revealed the involvement of the T4 and T5 vertebrae (asterisksin a).Sagittal (b) and axial (c) planes postcontrast T1-weighted images revealed the intraspinal (straight arrow) and posterior mediastinal (curved arrow) components of the mass, and spinal cord compression (dotted arrow). d) Sheets of medium-large cells with abundant pale cytoplasm, separated by alveolar fibrosis (H&E x200). e) Most tumor cells express CD23 (x200). f) Tumor cells also express MAL, with a cytoplasmic accentuation in the Golgi region (x400).

Yazar Katkıları: Çalışma konsepti/Tasarımı: Mİ, UAP, TT, RÖ, SP; Veri toplama: Mİ, UAP, RÖ; Veri analizi ve yorumlama: Mİ, UAP, RÖ; Yazı taslağı: Mİ, UAP, TT; İçeriğin eleştirel incelenmesi: TT, SP; Son onay ve sorumluluk: Mİ, UAP, TT, RÖ, SP; Teknik ve malzeme desteği: Mİ, UAP, RÖ; Süpervizyon: Mİ, UAP, TT, RÖ, SP; Fon sağlama (mevcut ise): yok. Etik Onay: Bu çalışma olgu sunumu olması nedeniyle etik onay gerekmemektedir.

Hakem Değerlendirmesi: Editoryal değerlendirme.

Çıkar Çatışması: Yazarlar çıkar çatışması beyan etmemişlerdir. Finansal Destek: Yazarlar finansal destek beyan etmemişlerdir

Author Contributions: Concept/Design: MÍ, UAP, TT, RÖ, SP; Data acquisition: MÍ, UAP, RÖ; Data analysis and interpretation: MÍ, UAP, RÖ; Drafting manuscript: MÍ, UAP, TT; Critical revision of manuscript: TT, SP; Final approval and accountability: MÍ, UAP, TT, RÖ, SP; Technical or material support: MÍ, UAP, RÖ; Supervision: MÍ, UAP, TT, RÖ, SP; Securing funding (if available): n/a.

Ethical Approval: Ethical approval is not required due to the fact that this study is a case report.

Peer-review: Editorial review.

Conflict of Interest: Authors declared no conflict of interest. Financial Disclosure: Authors declared no financial support

REFERENCES

- Swerdlow SH, Campo E, Harris NL, Jaffe ES, Pileri SA, Stein H et al. WHO Classification of Tumors of Haematopoietic and Lymphoid Tissues. Revised 4th ed. Geneva, WHO, 2017.
- Bhatt VR, Mourya R, Shrestha R, Armitage JO. Primary mediastinal large B-cell lymphoma. Cancer Treat Rev. 2015;41:476-85.
- Copie-Bergman C, Plonquet A, Alonso MA, et al. MAL expression in lymphoid cells: further evidence for MAL as a distinct molecular marker of primary mediastinal large B-cell lymphomas. Mod Pathol. 2002;15:1172-80.
- Dorfman DM, Shahsafaei A, Alonso MA. Utility of CD200 immunostaining in the diagnosis of primary mediastinal large B cell lymphoma: comparison with MAL, CD23, and other markers. Mod Pathol. 2012;25:1637-43.
- Yuan J, Wright G, Rosenwald A et al. Identification of primary mediastinal large B-cell lymphoma at nonmediastinal sites by gene expression profiling. Am J Surg Pathol. 2015;39:1322.