

LETTER TO THE EDITOR

Unresolved pain in a middle-aged woman: an integrated family medicine approach

Orta yaşlı bir kadında çözülmemiş ağrı: entegre bir aile hekimliği yaklaşımı

Halime Seda Küçükerdem¹, Olgu Aygün¹, Özden Gökdemir²

¹Bozyaka Research and Training Hospital, Department of Family Medicine, İzmir, Turkey ²Izmir University of Economics, Faculty of Medicine, Department of Family Medicine, İzmir, Turkey

To the Editor,

Pain is a frequent concern encountered in the daily practice of family medicine. The core attributes of the "family medicine discipline," including patientcenteredness, a holistic approach, maintaining longterm relationships, effective problem management, resource coordination, and attentiveness to practice organization, are essential in addressing this issue¹.

This case study delves into the diagnostic path of a 47-year-old woman who exhibited vague symptoms, including fever, pain, and anosmia. Initially, she was suspected of having COVID-19, and she received prescribed treatment, which did not lead to complete symptom resolution. This article not only highlights the diagnostic insights but also underscores the significance of an integrated family medicine approach in handling intricate cases. The continuous involvement of a family physician throughout the journey facilitated comprehensive care, leveraging the expertise of various medical specialties and enhancing patient outcomes².

In addition to describing the diagnostic procedure and imaging outcomes, this case study emphasizes the synergistic relationship between family medicine and other specialist professions, highlighting the critical significance of a thorough and allencompassing approach to patient treatment³.

The patient, grappling with enduring pain, sought additional medical assistance. A family physician, acting as the pivotal coordinator, orchestrated the patient's care and involved specialists in rheumatology and gynecology. This collaborative strategy guaranteed a thorough assessment, encompassing various imaging modalities, including non-contrast MRI of the sacroiliac joint, contrastenhanced pelvic magnetic resonance imaging (MRI), and suprapubic ultrasonography³. (Figure 1).

The initial non-contrast MRI revealed irregularity and narrowing of joint surfaces, focal bone marrow edema, and sacroiliitis activation. Subsequent imaging studies detected an 8 cm cystic lesion in the right adnexa, a Bartholin's cyst, and a calcified myoma uteri^{3,4}.(Figure 2)

The family medicine approach played a pivotal role in effectively managing this intricate case. The engagement of a family physician ensured the continuity of care, a thorough and all-encompassing evaluation, as well as the appropriate referrals to relevant specialties. Through the coordination of diverse medical perspectives, the team successfully identified and addressed the multiple factors contributing to the patient's symptoms^{3,4}.

Pain Management in Primary Care: Effective pain management stands as a critical cornerstone of primary care. Within this realm, family physicians assume a pivotal role in both evaluating and addressing pain utilizing a wide array of approaches, encompassing both pharmacological and nonpharmacological interventions. Thorough pain management serves to enhance the quality of life for patients and significantly bolsters the comprehensive nature of patient care⁵. The initial assessment entails

Address for Correspondence: Ozden Gökdemir, Izmir University of Economics, Faculty of Medicine, Department of Family Medicine, İzmir, Turkey E- mail: gokdemirozden@gmail.com Received: 13.06.2023 Accepted: 13.08.2023 Küçükerdem et al.

comprehending the pain's nature, intensity, frequency, and the factors that worsen or alleviate it. In this process, the McGill Pain Questionnaire and the Visual Analog Scale (VAS) stand as common tools utilized for evaluating and tracking pain levels⁶.

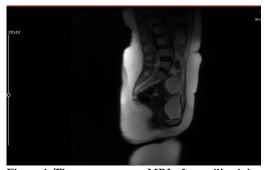

Figure 1. The non-contrast, MRI of sacroiliac joint: "joint surfaces exhibit irregularity and narrowing. In the posterior, more prominent articular surfaces on the right in the fat-suppressed axial and coronary sequences, there is focal bone marrow edema and sacroiliitis activation. The right adnex within the sections showed an 8 cm cystic appearance. MRI and USG of the lower abdomen are advised."

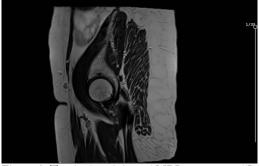

Figure 2. The iv drug injected MRI report was: "In TSE sequences, pre- and post-contrast multiplanar images were obtained. Not enough bladder is present to allow for examination. Bartholin's cyst, a 7 mm-diameter cyst, is seen on the right posterolateral wall distal to the vagina.

Right ovarian lodge imaging reveals a homogeneous internal cyst measuring 36x27mm, a suspicious discontinuity in the lateral wall of the cyst, and significant free fluid levels surrounding the cyst. The results have important implications for cyst rupture. The left ovarian lodge had no obvious radiopathology. At the level of the uterine fundus, a solid lesion measuring 23x17mm and appearing T1-T2 hypointense is seen. In postcontrast series, there is peripheral enhancement (calcified myoma uteri). Signals from muscles, other soft tissues, and bone structures are all normal."

Community-Based Cancer Screening Program: Community-based cancer screening programs play a pivotal role in the early detection of cancer and enhancing patient outcomes. These initiatives strive to reach the intended population, offering accessible and affordable screening services. They encompass awareness campaigns, screening tests, and ongoing care. These programs have proven to be effective in reducing cancer mortality rates and advocating for timely interventions^{6,7}.

Community engagement is paramount in these programs, and various methods are employed to raise awareness, such as health talks, distributing brochures, utilizing digital media, and organizing screening camps⁷. These typically encompass cancer screening tests, such as mammograms for breast cancer, Pap smears for cervical cancer, and colonoscopy for colorectal cancer^{8,9}.

Post-screening follow-up care is equally vital. Individuals with positive screening tests are referred for confirmatory diagnostic tests and, if necessary, subsequent treatment. These programs have demonstrated a notable reduction in cancer mortality rates, particularly for breast and colorectal cancer, as a result of early detection and prompt treatment⁹.

The active participation of family medicine in such cases ensures a thorough evaluation, suitable referrals, and the continuity of care, ultimately leading to improved patient satisfaction and overall wellbeing ^{2,3} Family physicians also have a crucial role in pain management and community-based cancer screening programs, making significant contributions to the holistic care of patients^{4,6}.

This case study emphasizes the importance of a comprehensive family medicine approach in addressing complex cases involving unresolved pain. Through their role as a central point of contact, family physicians can foster effective collaboration among diverse specialists, ultimately leading to enhanced patient outcomes.

Ethical Approval: The research plan was approved by the Izmir University of Economics, Ethics Committee. The case provided informed xonsent. Peer-review: Editorial review.

Author Contributions: Concept/Design : HSK, OA, OG; Data acquisition: HSK, OA, OG; Data analysis and interpretation: HSK, OA, OG; Drafting manuscript: HSK, OA, OG; Critical revision of manuscript: HSK, OA, OG; Final approval and accountability: HSK, OA, OG; Technical or material support: HSK, OA, OG; Supervision: HSK, OA, OG; Securing funding (if available): n/a.

Volume 48 Year 2023

Conflict of Interest: All the authors declare that there's no conflict of interest.

Financial Disclosure: Authors declared no financial support Acknowledgement: All of the authors would like to thank Mr Simon Mumford for his English language editing.

REFERENCES

- Cubaka VK, Dyck C, Dawe R, Alghalyini B, Whalen-Browne M, Cejas G et al. A global picture of family medicine: the view from a WONCA Storybooth. BMC Fam Pract. 2019;20:129.
- Fukuta H, Ohte N, Mukai S, Saeki T, Asada K, Wakami K et al. Elevated plasma levels of B-type natriuretic Peptide but not C-reactive protein are associated with higher red cell distribution width in patients with coronary artery disease. Int Heart J. 2009;50:301-12.
- van der Heide I, Snoeijs S, Quattrini S, Struckmann V, Hujala A, Schellevis F et al. Patient-centeredness of integrated care programs for people with multimorbidity. Results from the European ICARE4EU project. Health Policy. 2018;122:36-43.

- Moro F, Esposito R, Landolfo C, Froyman W, Timmerman D, Bourne T et al. Ultrasound evaluation of ovarian masses and assessment of the extension of ovarian malignancy. Br J Radiol. 2021;94:1125.
- 5. Garimella V, Cellini C. Postoperative pain control. Clin Colon Rectal Surg. 2013;26:191-6.
- Gokdemir O, Kartal M. Community-based screening: reaching the target population. Turkish Journal of Family Medicine and Primary Care. 2020;14:368-76.
- Schreuders EH, Ruco A, Rabeneck L, Schoen RE, Sung JJ, Young GP, Kuipers EJ. Colorectal cancer screening: a global overview of existing programmes. Gut. 2015;64:1637-49.
- Aygün O, Gökdemir Ö, Bulut Ü, Yaprak S, Özçakar N. Evaluation of women's beliefs about pap smear screening using the health belief model scale. Journal of Istanbul Faculty of Medicine. 2020;83:421-6.
- Batur ÜB. Aile hekimliğinde erişkin kolon, meme, serviks kanseri taramaları. in Aile Sağlığı Merkezi Yönetimine Güncel Yaklaşım (Ed Ö Gökdemir):107-117. Ankara, Akademisyen Kitabevi, 2021.